

# DISEASES OF THE EAR



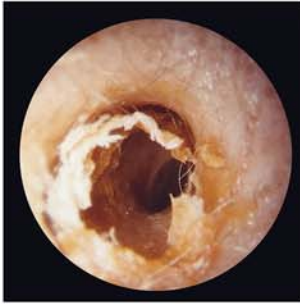

Figure 1. Epithelial Migration



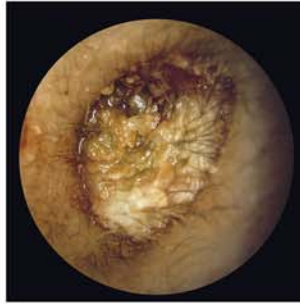

Figure 2. Keratosis Obturans



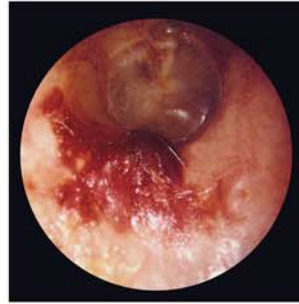

Figure 3. Hematoma



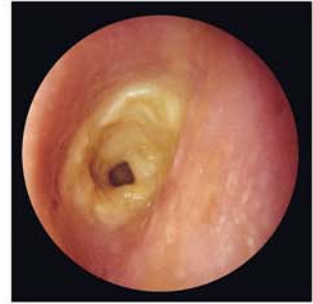

Figure 4. Chronic Otitis Externa



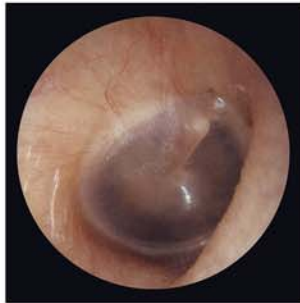

Figure 5. Epithelial Migration



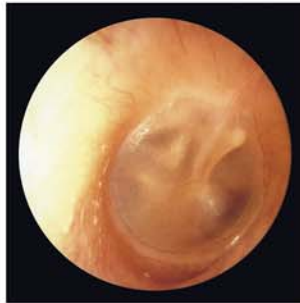

Figure 6. Normal Tympanic Membrane (right)



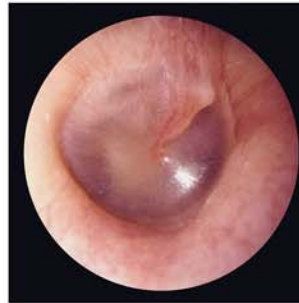

Figure 7. Normal Tympanic Membrane (right)



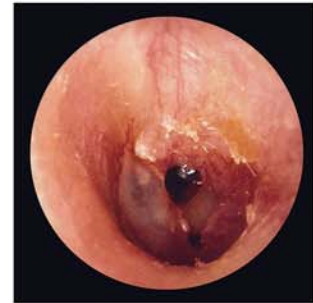

Figure 8. Traumatic Perforation



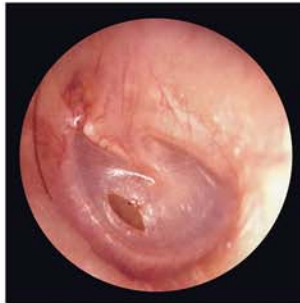

Figure 9. Incision in the Eardrum



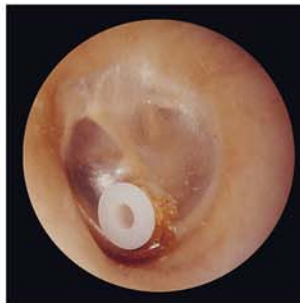

Figure 10. Ventilation Tube



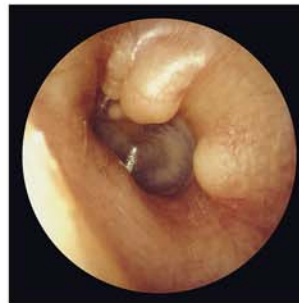

Figure 11. Bony Exostoses



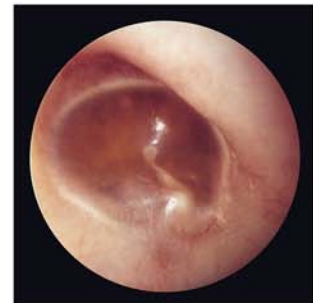

Figure 12. Serous Otitis Media



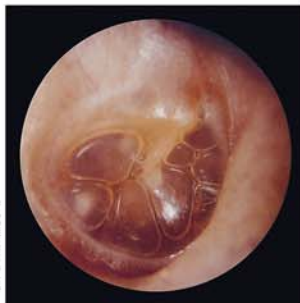

Figure 13. Serous Otitis after Auto Inflation



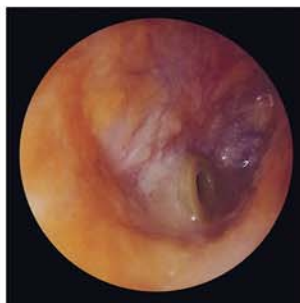

Figure 14. Mucoid Otitis Media with Ventilation Tubes



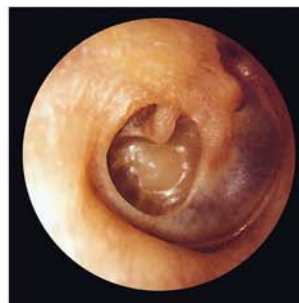

Figure 15. Retraction Pockets



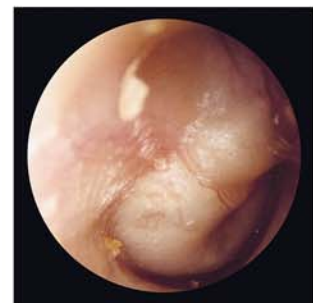

Figure 16. Advanced Congenital Cholesteatoma

OT-C-ADH155-1

**MedRx**  
www.medrx-usa.com

1200 Starkey Rd. #105, Largo, FL 33771  
Toll Free: 888-392-1234 • 727-584-9600 • Fax: 727-584-9602

Reprinted with permission from *The Hearing Journal*, Vol 48, No 6.  
Derived from *Diseases of the Ear: A Pocket Atlas*, 1995, Manticore Publications with permission.